
WORKSHOP HÜFTARTHROSKOPIE

arthroskopische Anatomie, Operationsplanung, Umsetzung

C. Dora,

Orthopädie

Universität Zürich, Balgrist

www.balgrist.ch



LAGERUNG



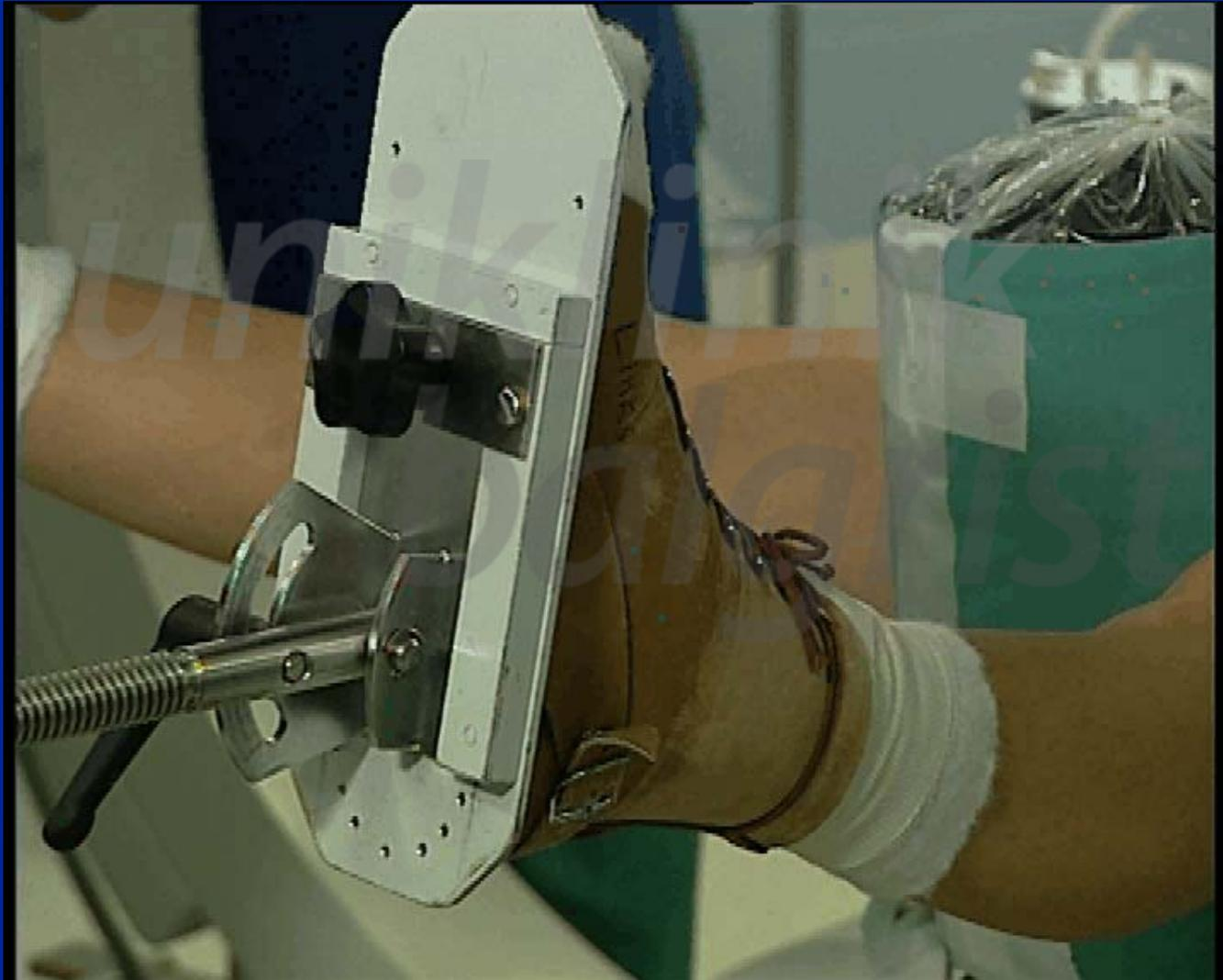

DISTRAKTION



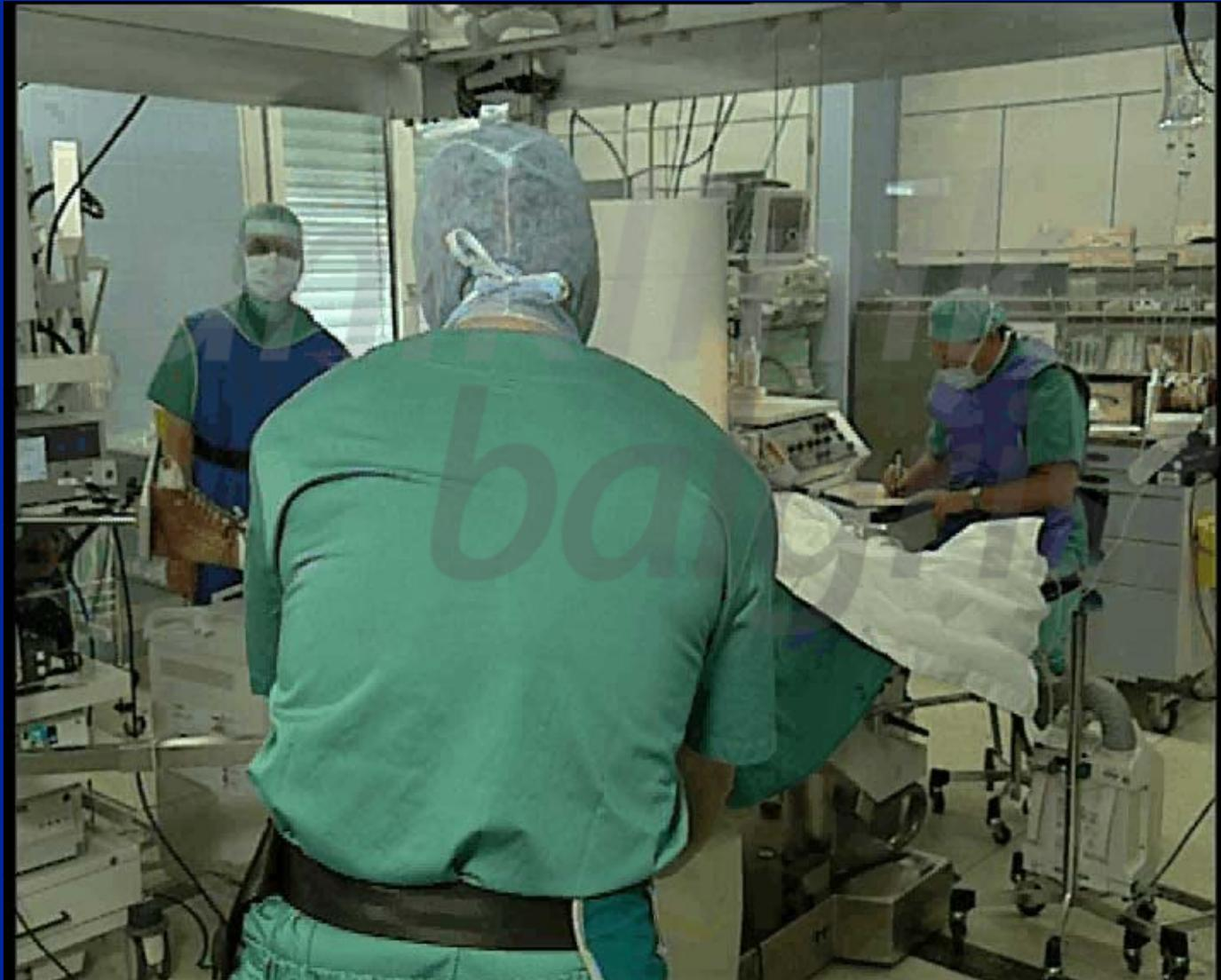

ERSTES PORTAL

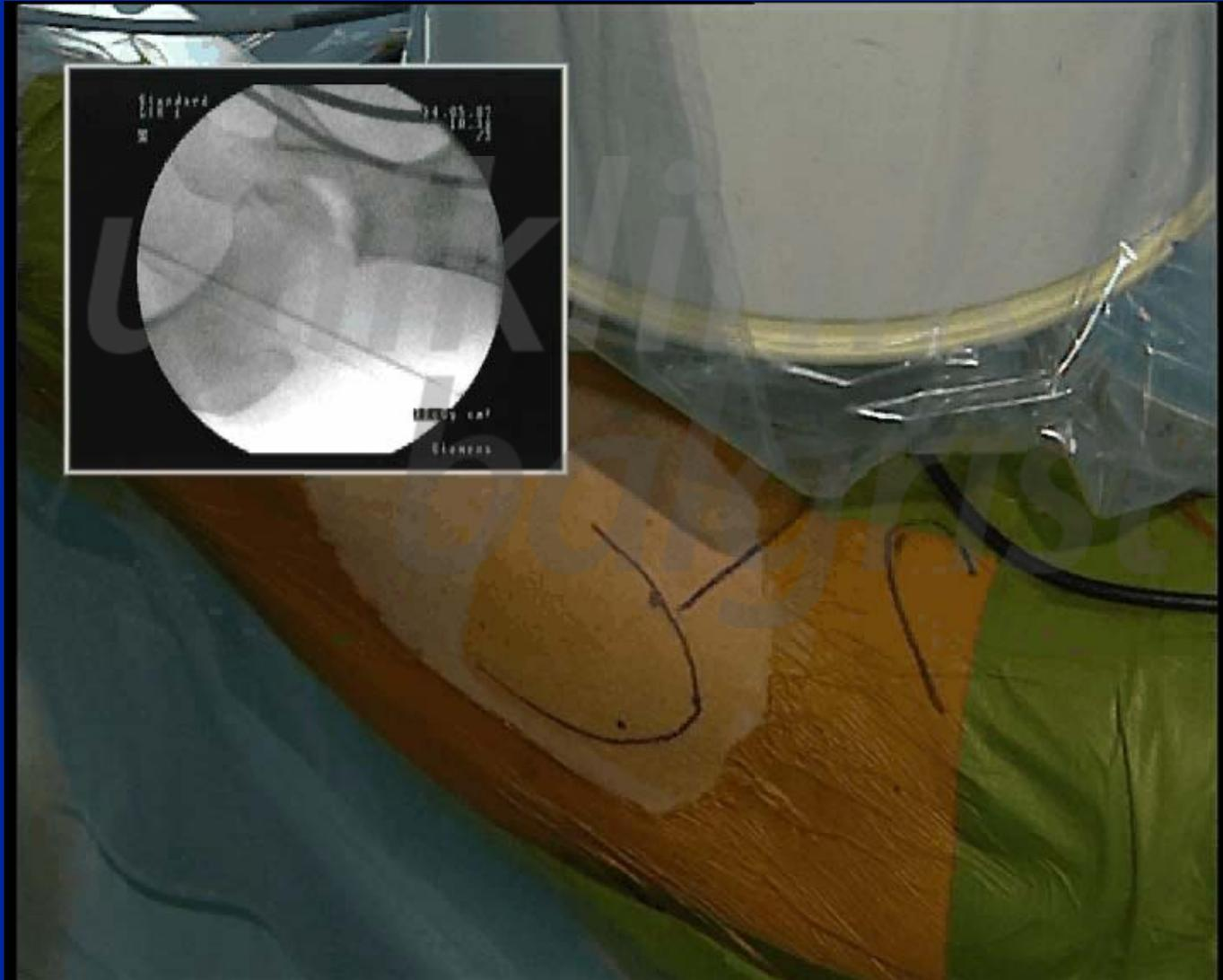

ZWEITES PORTAL



uniklinik
balgrist

KAPSELDREIECK



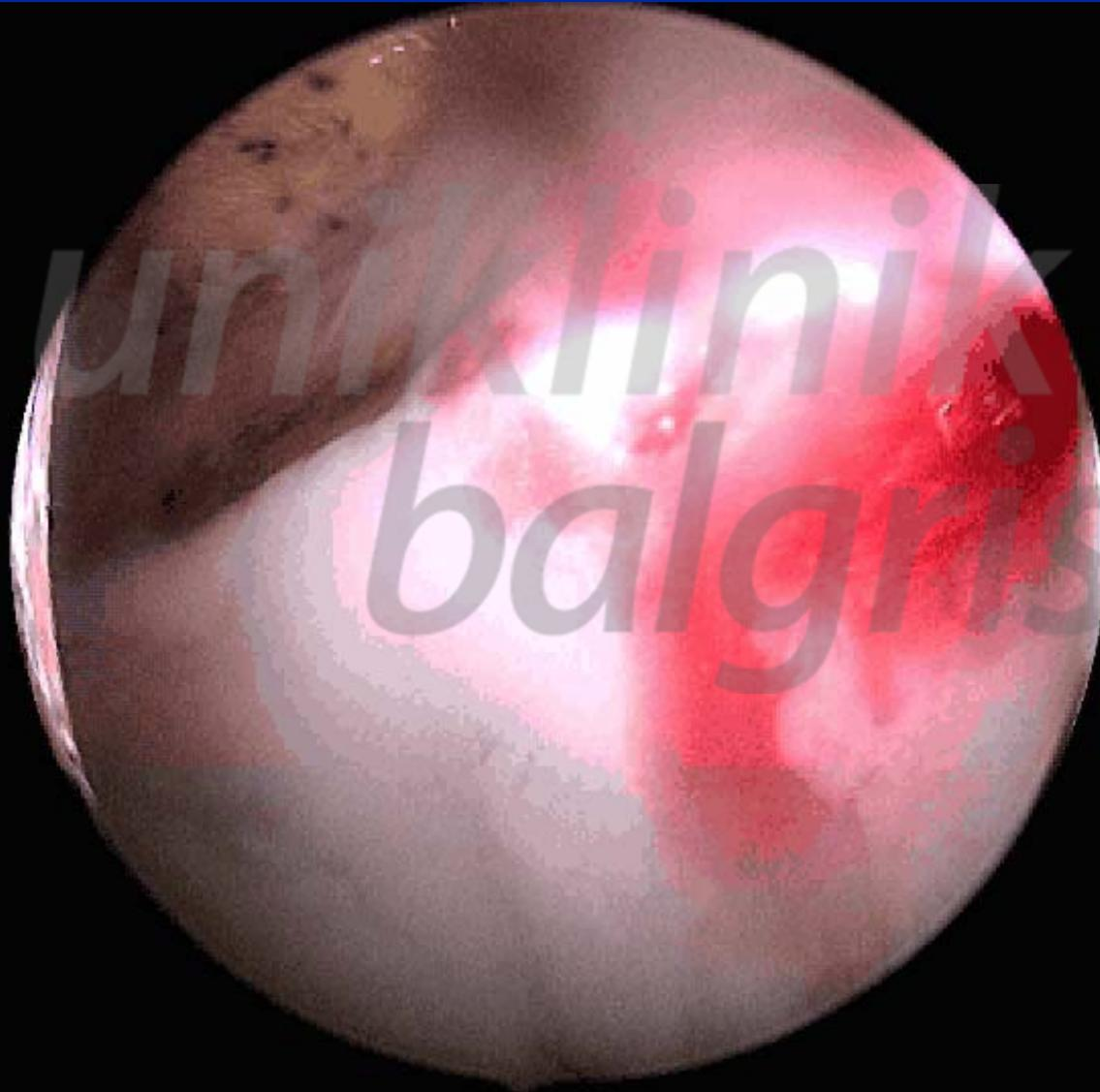

KAPSELDREIECK



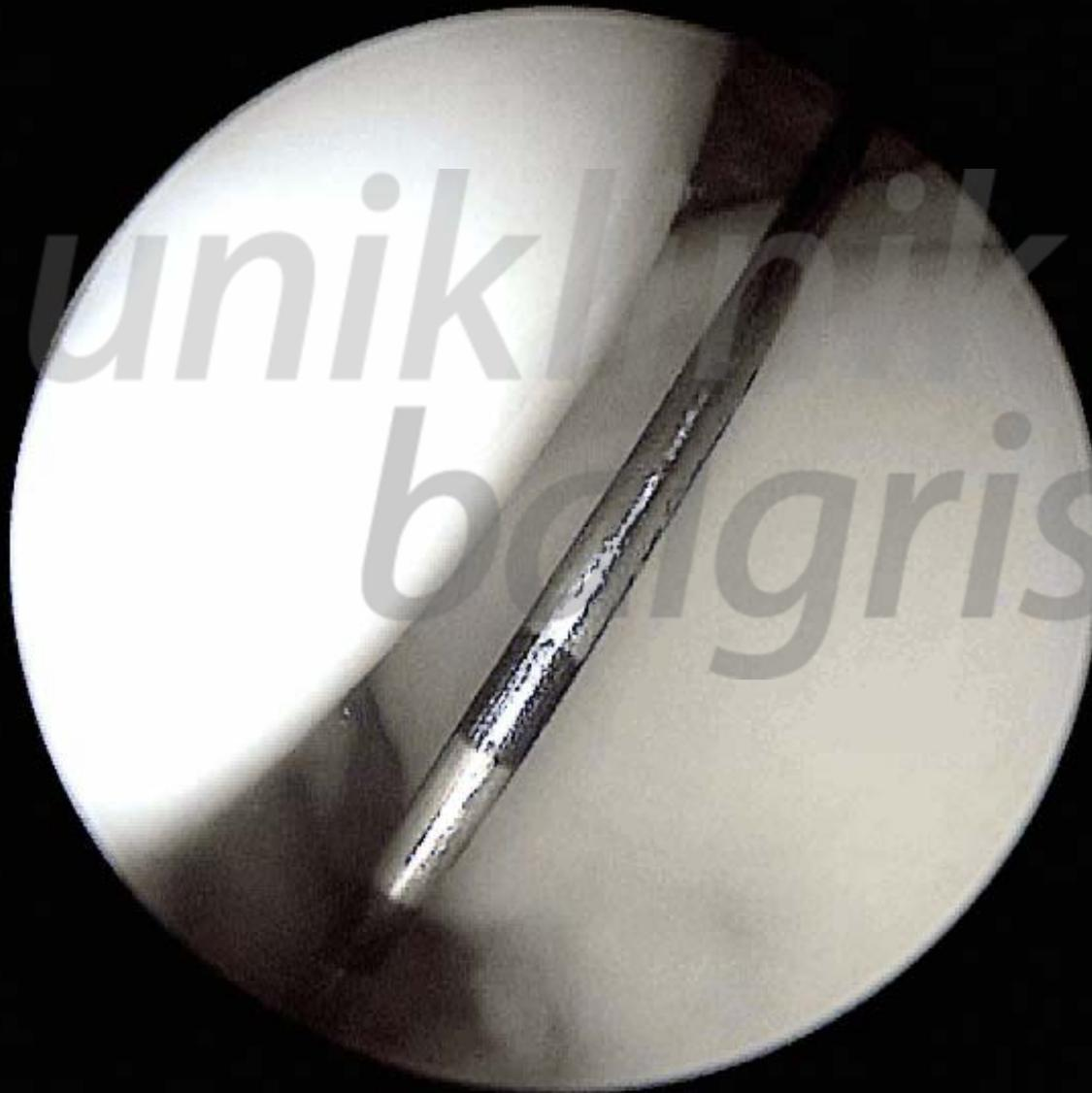

SPÜLEN, ENTLÜFTEN



DIAGNOSTIK: KNORPELRISS, TEPPICH



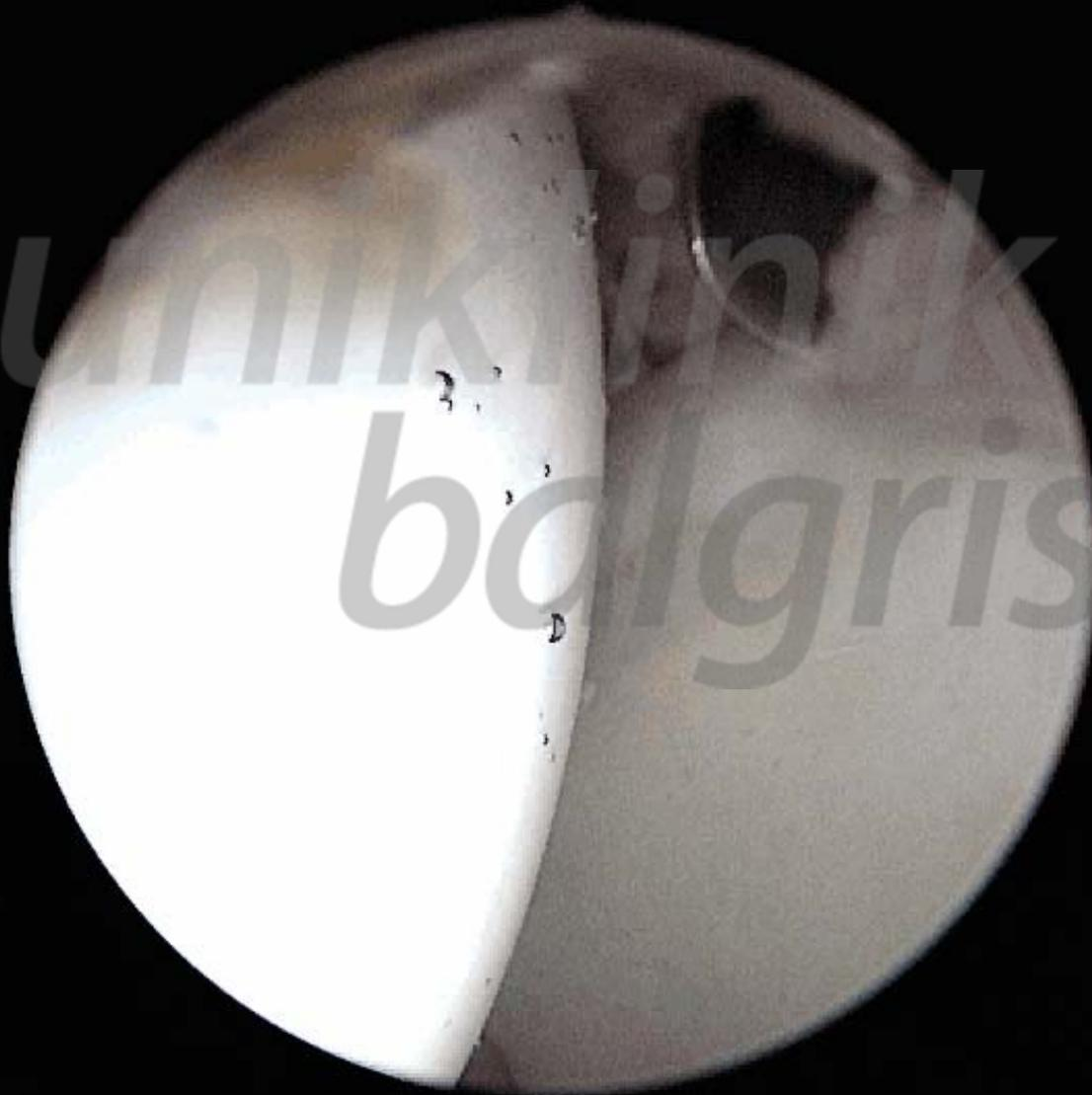

FOSSA UND LIG. CAPITIS FEMORIS



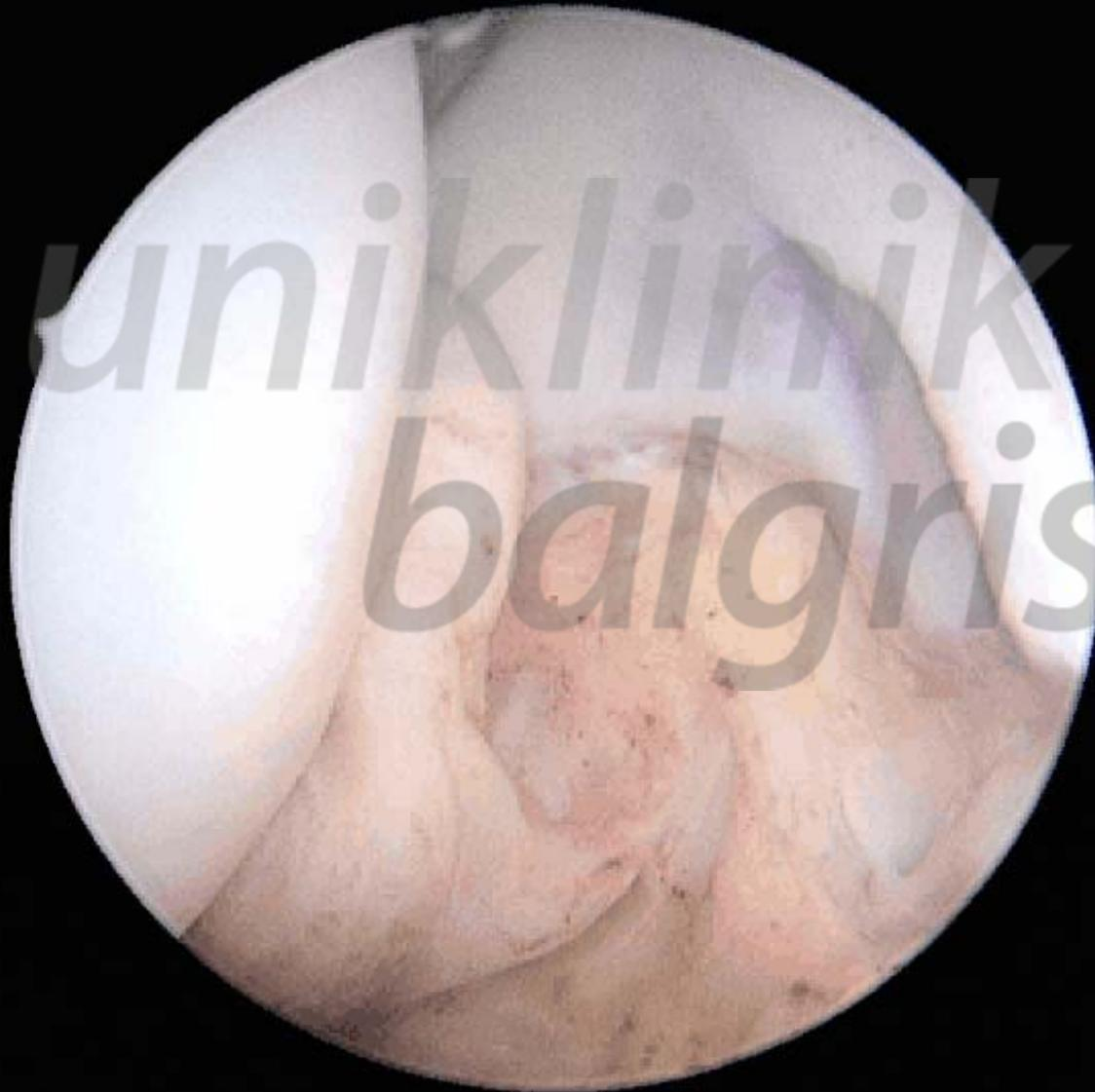

HINTERHORN



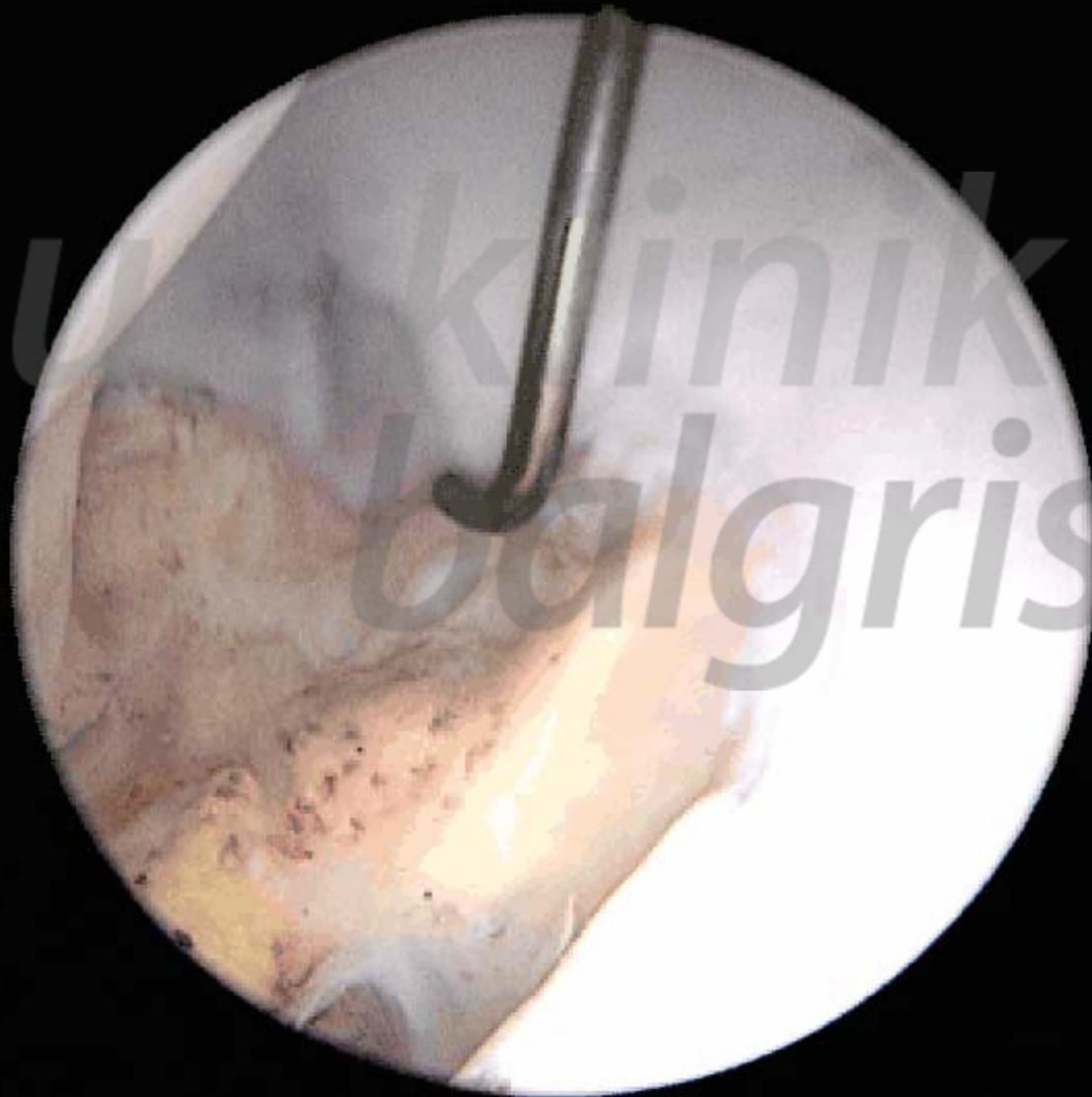

SWITCH



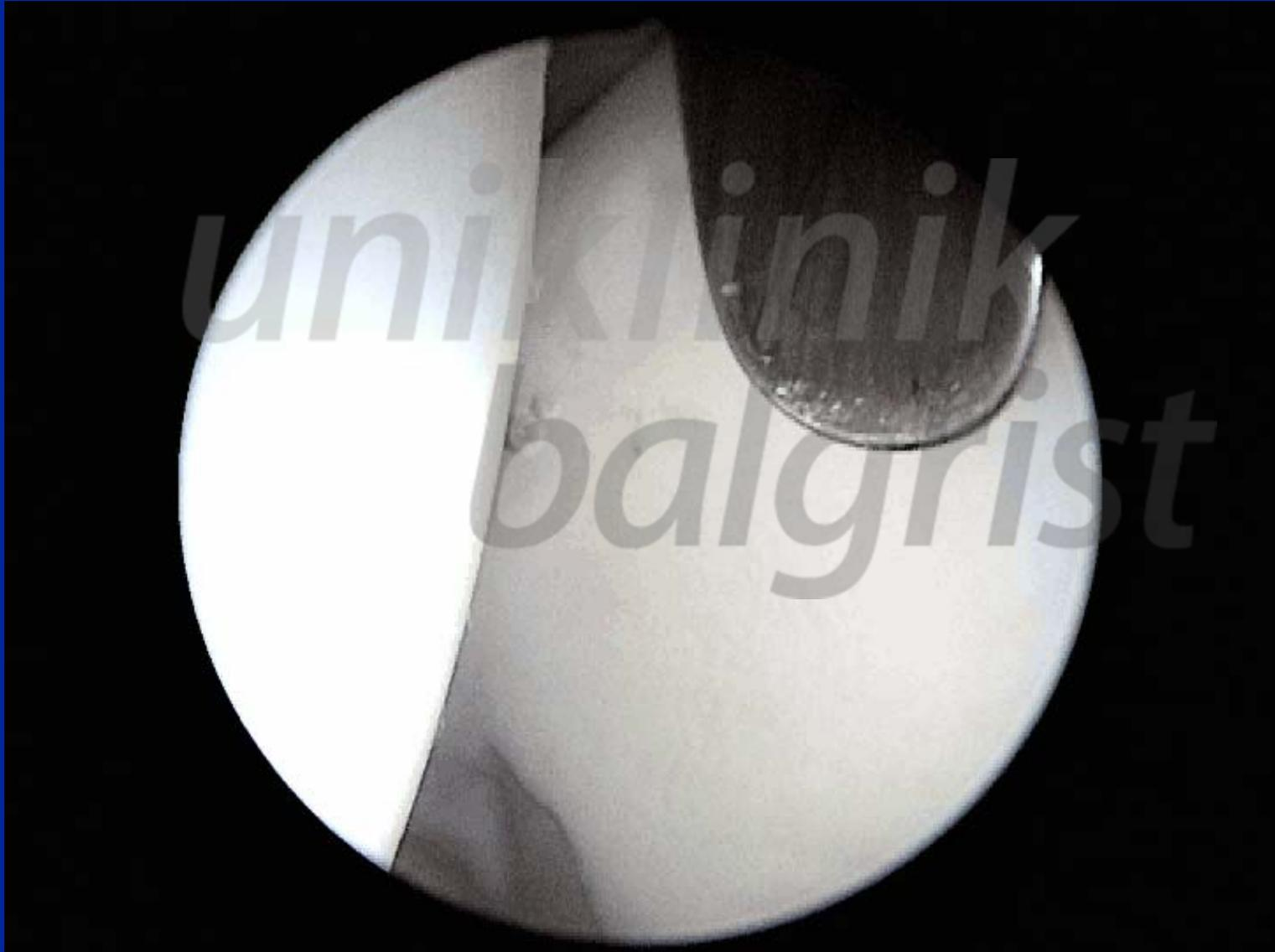

ANTEROLATERALES PORTAL



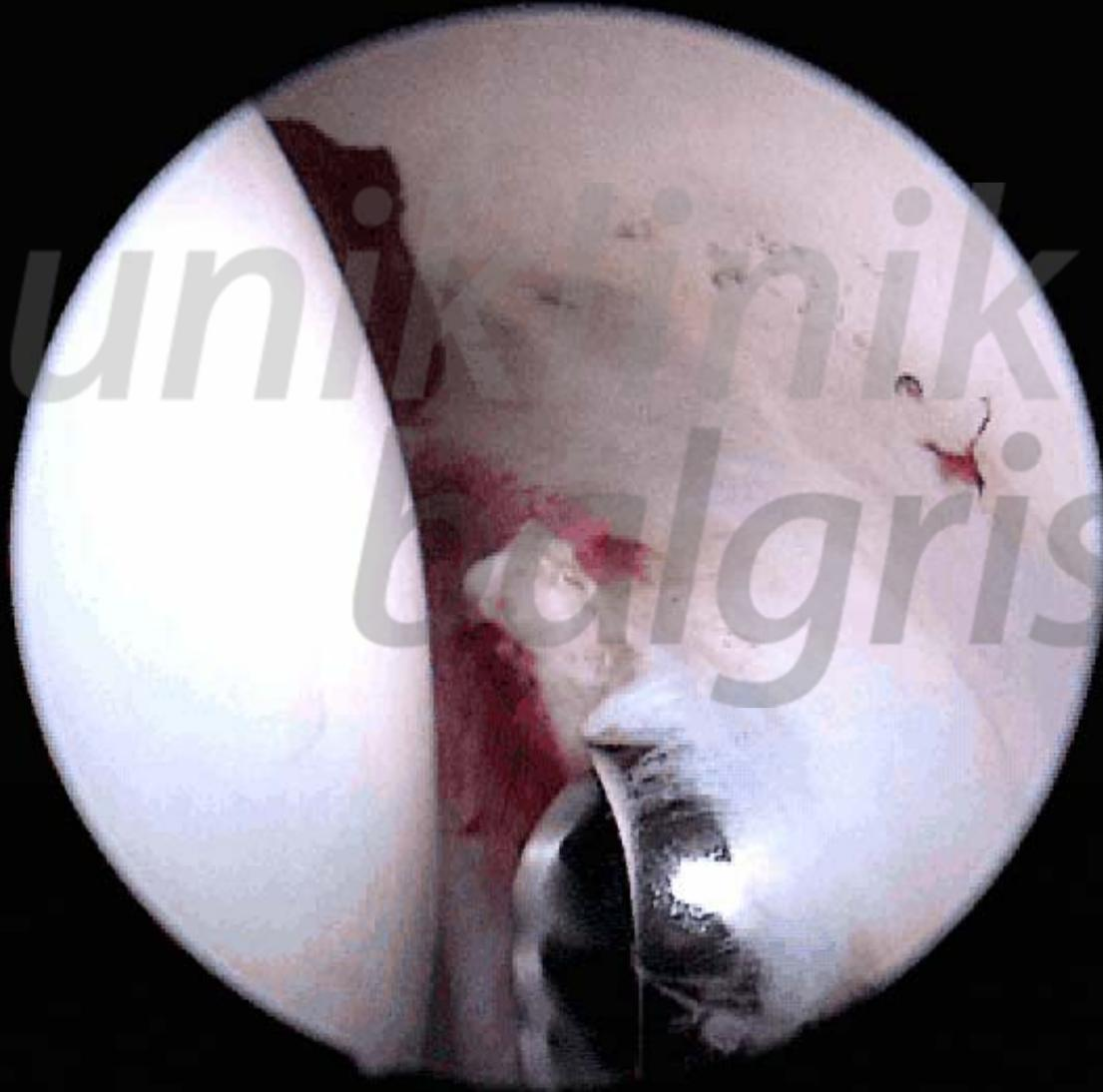

ANTEROPOSTERIORES BECKENBILD



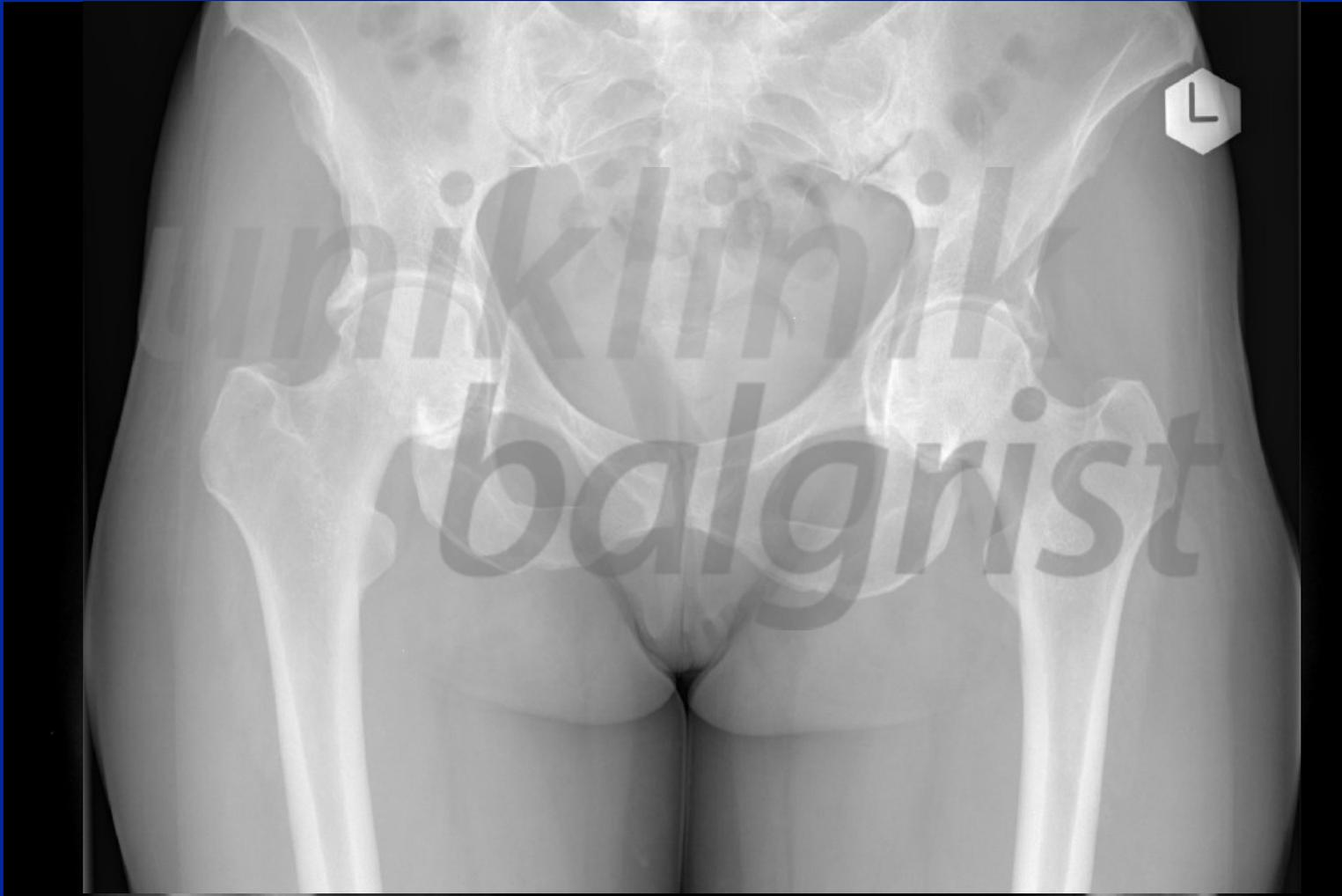

cross-over sign / posterior wall sign

Reynolds D, JBJS 81-B:

281-8, 1999

uniklinik
balgrist

GUTE INDIKATIONEN

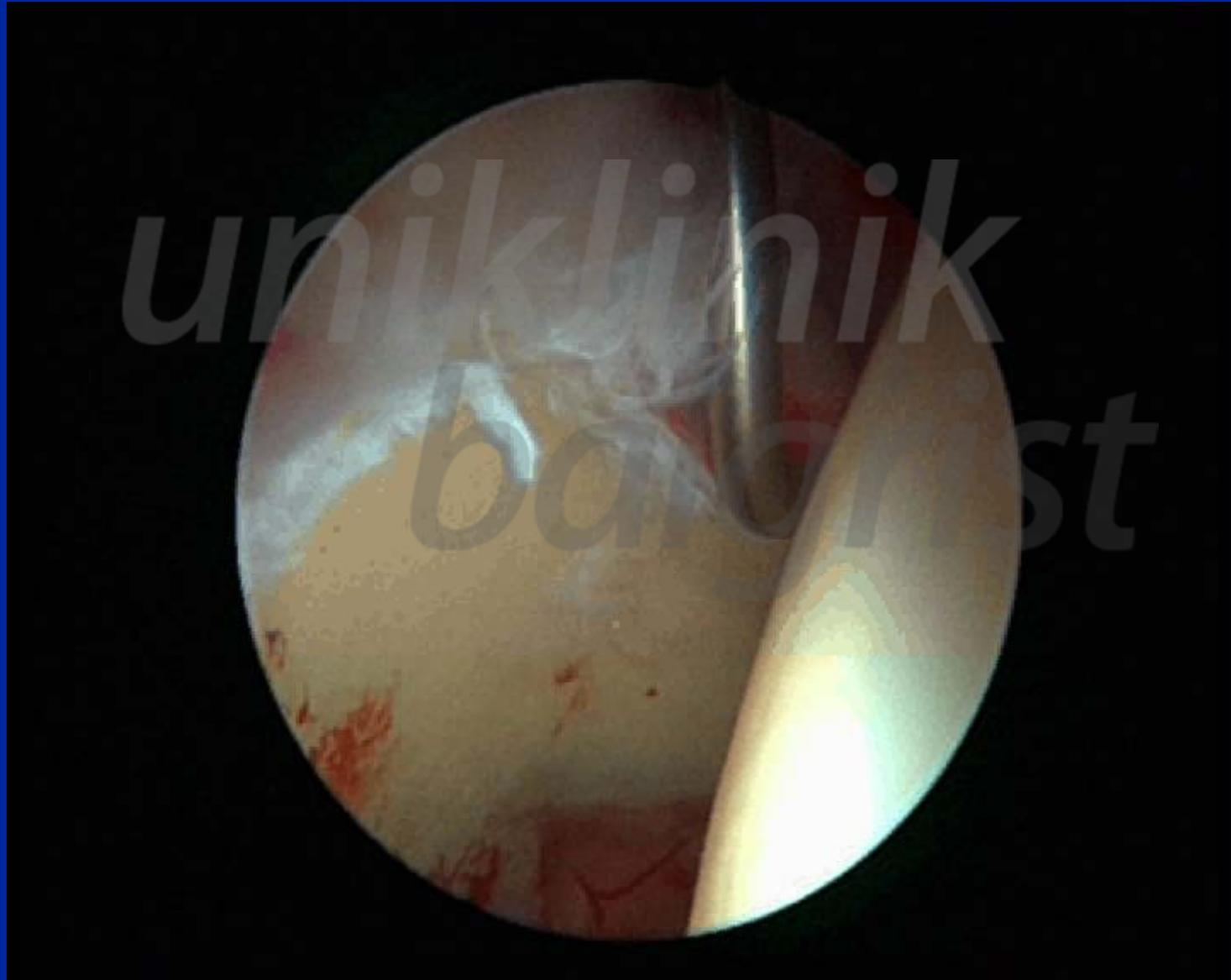

uniklinik
balgrist

GUTE INDIKATIONEN



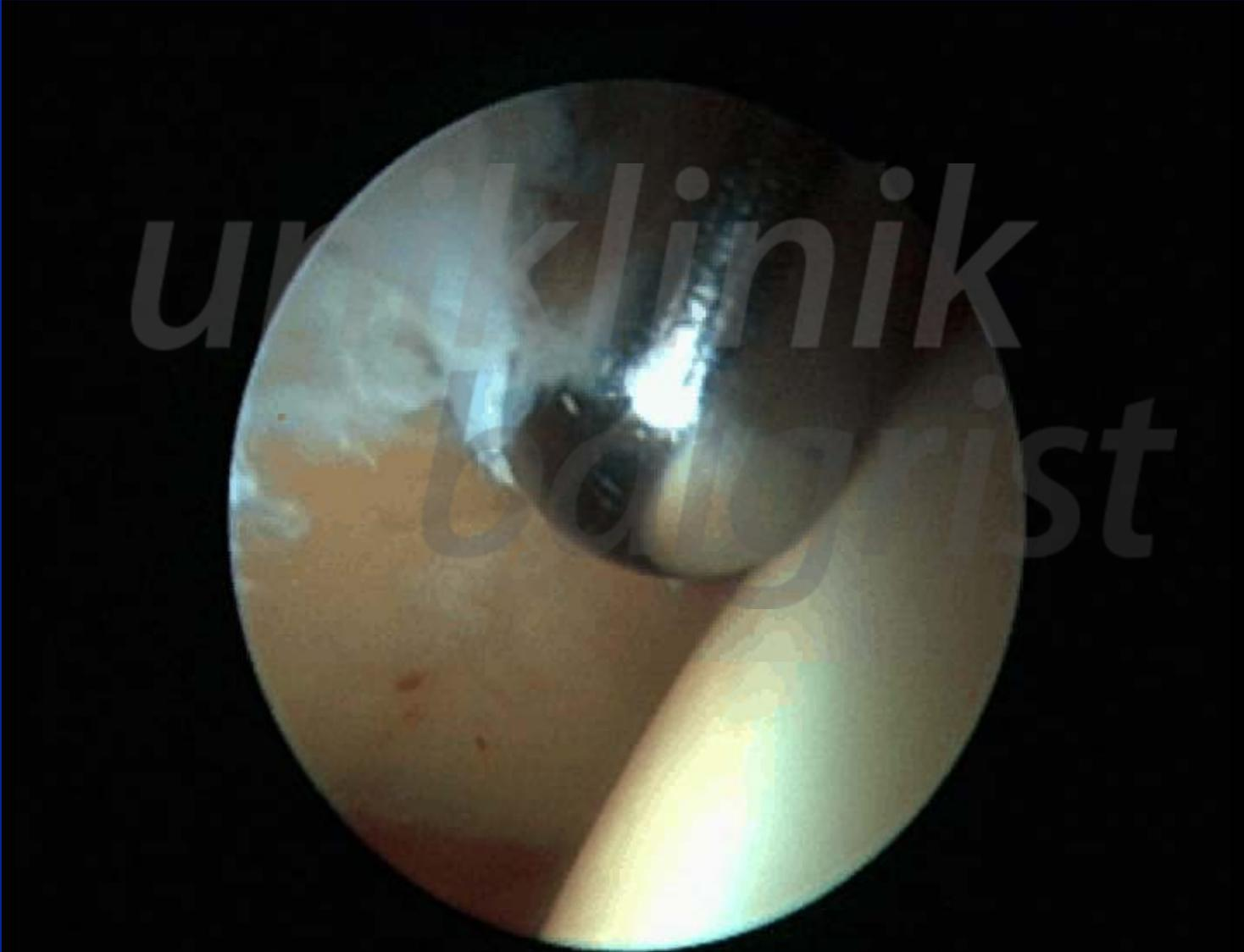

GUTE INDIKATIONEN

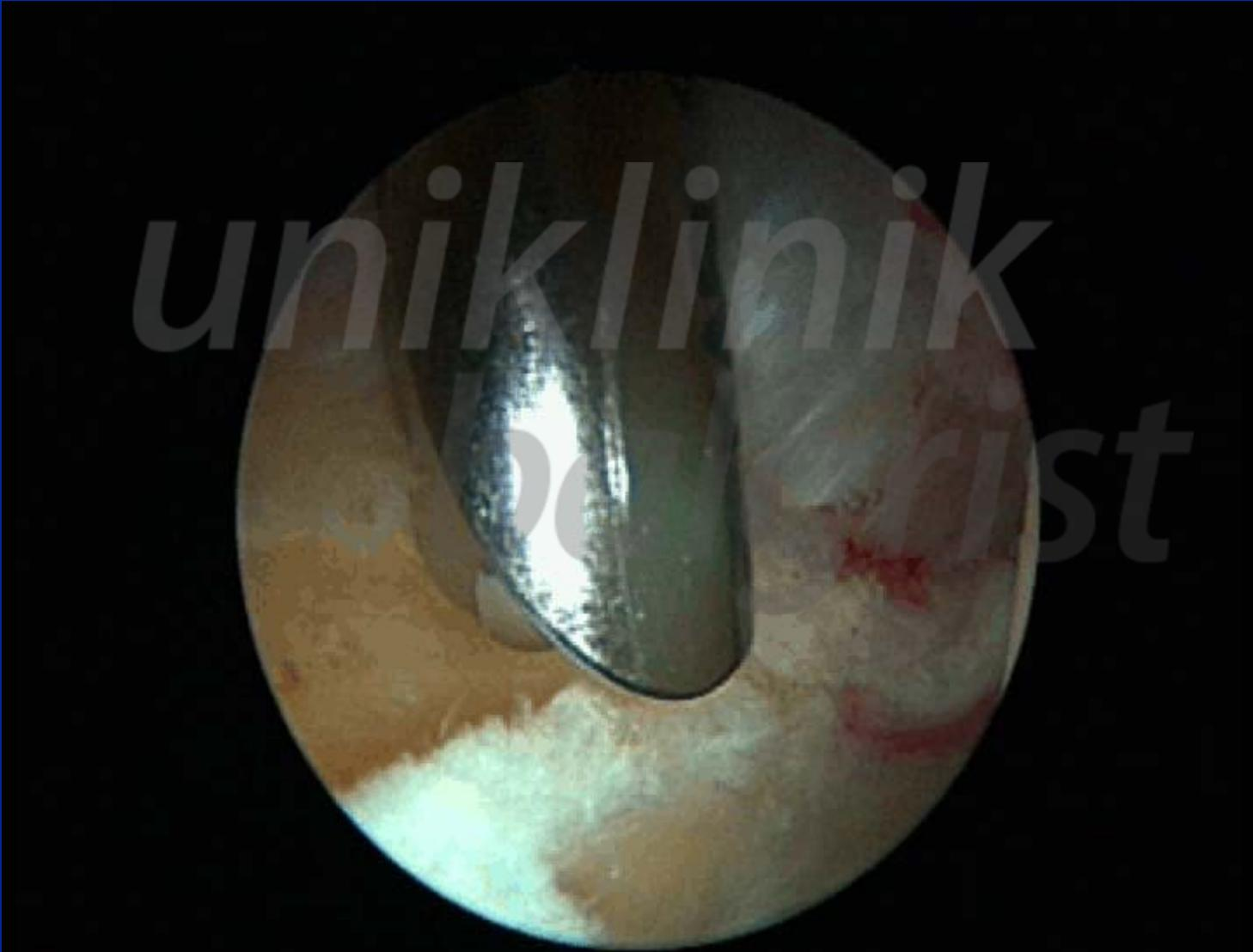

WECHSEL ZU PERIPHER

*uniklinik
balgrist*



ERSTE EINGESCHRÄNKTE ÜBERSICHT



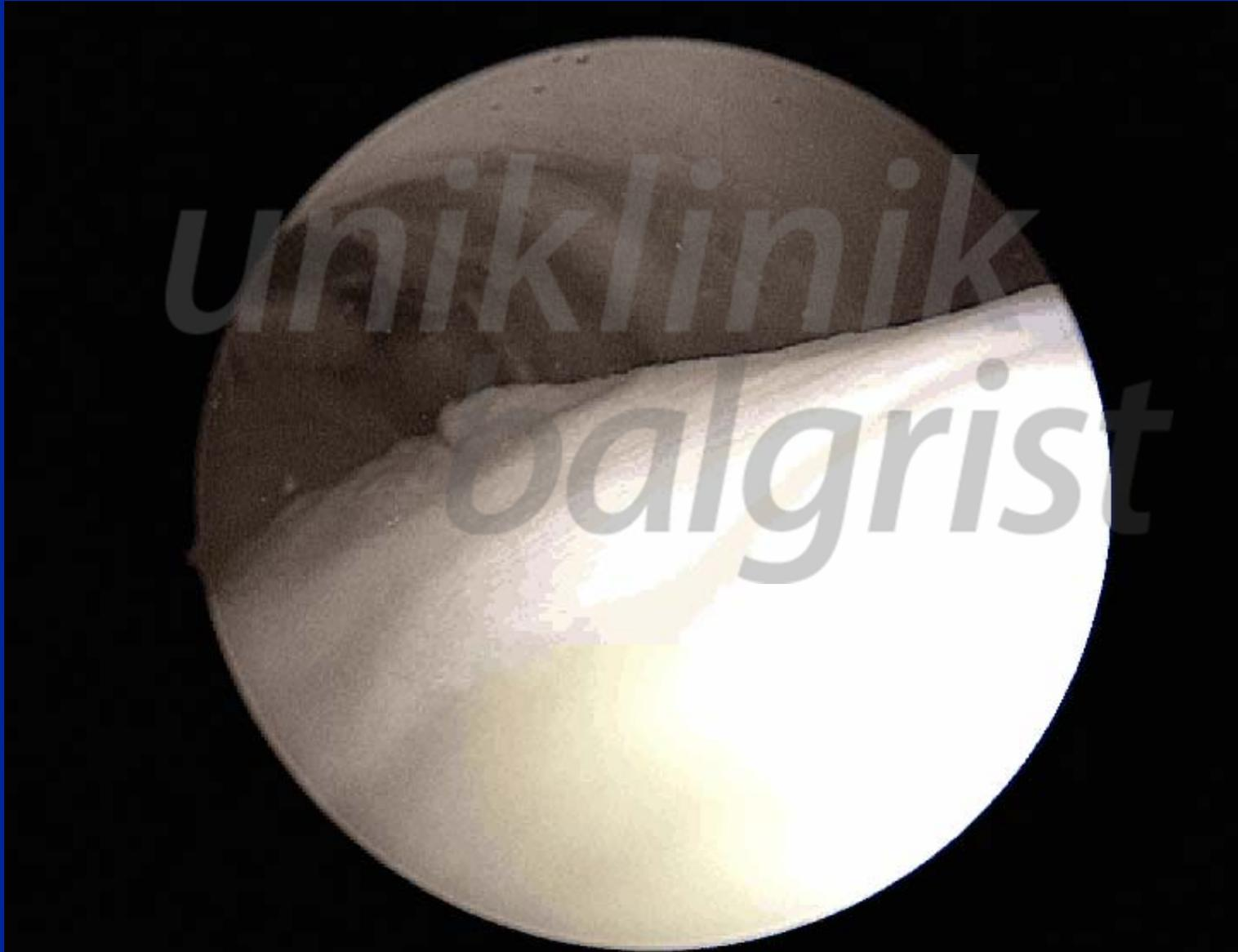

ZONA ORBICULARIS



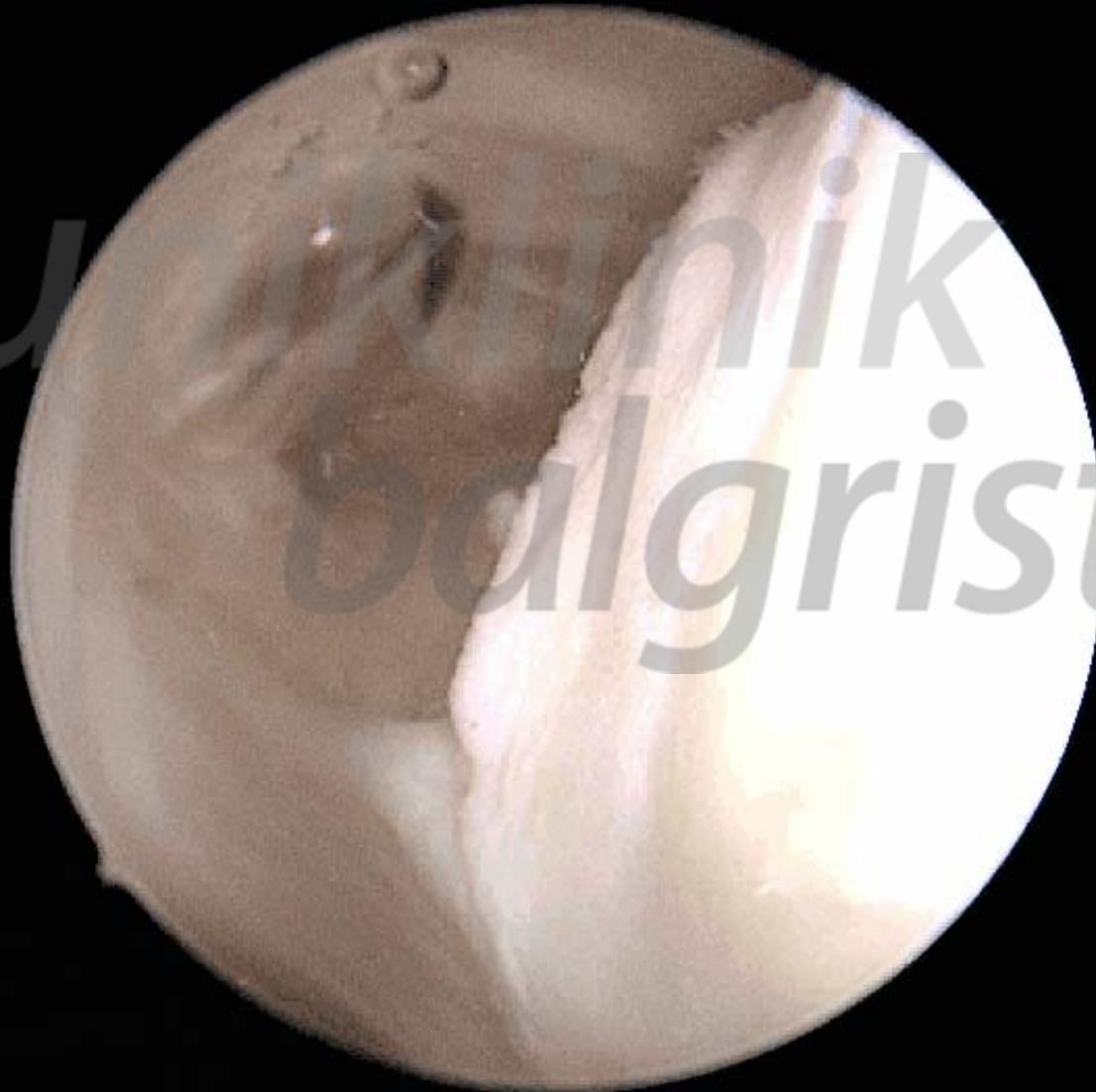

POSTEROSUPERIORES RETINACULUM



HÖHE DER KOPF-HALS-RESEKTION



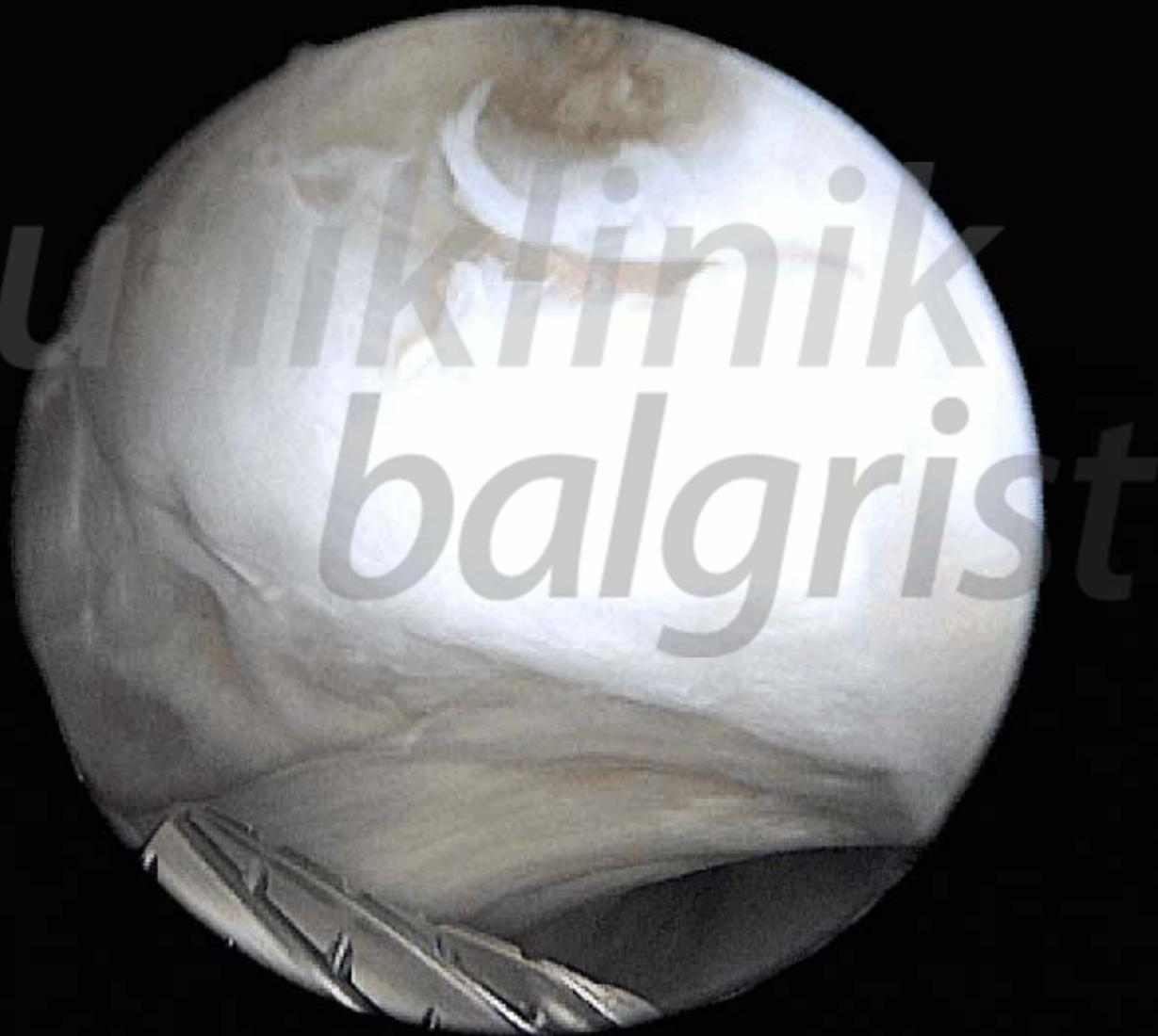

ANTEROINFERIORES RETINACULUM



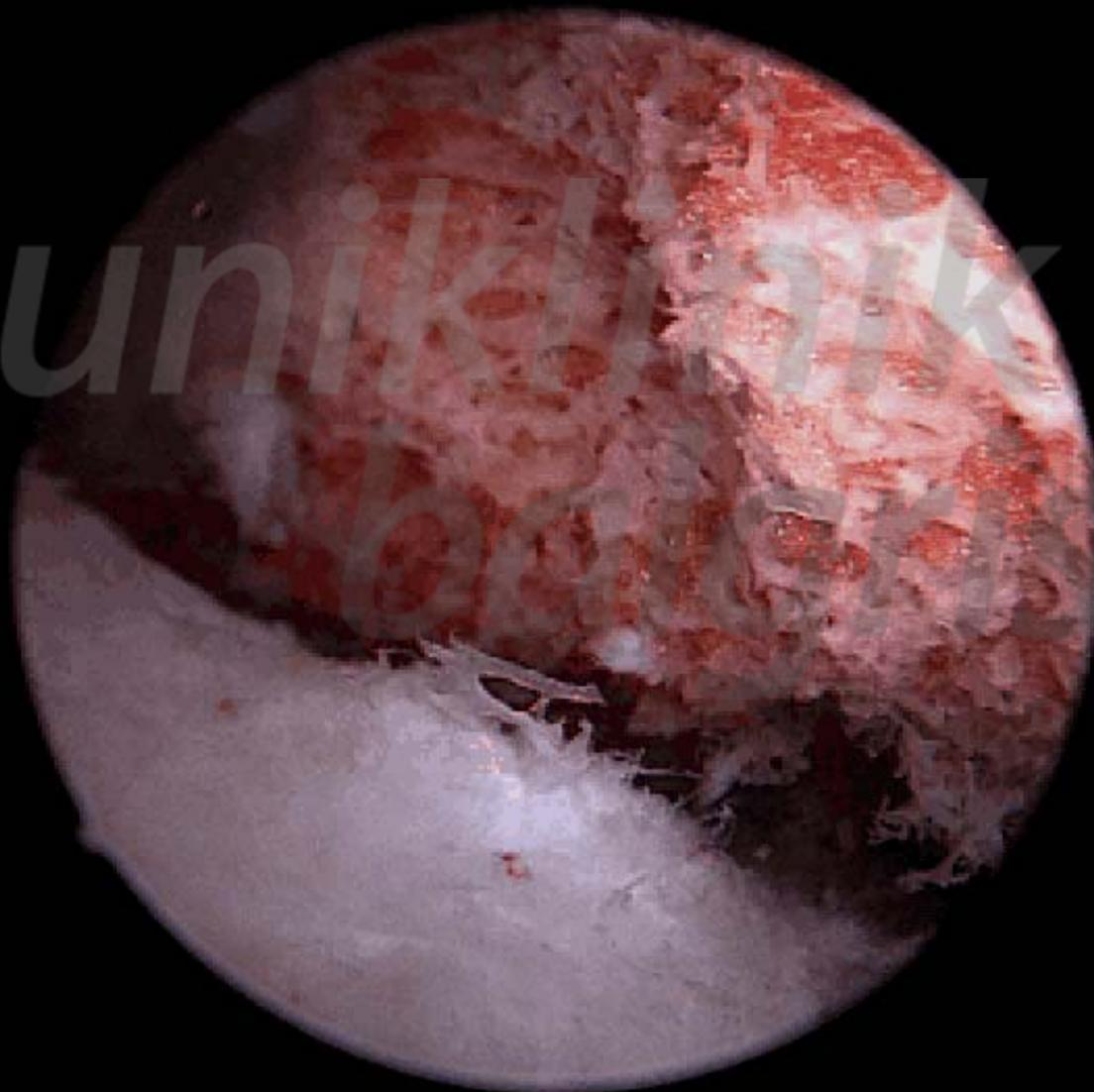

GUTE INDIKATIONEN

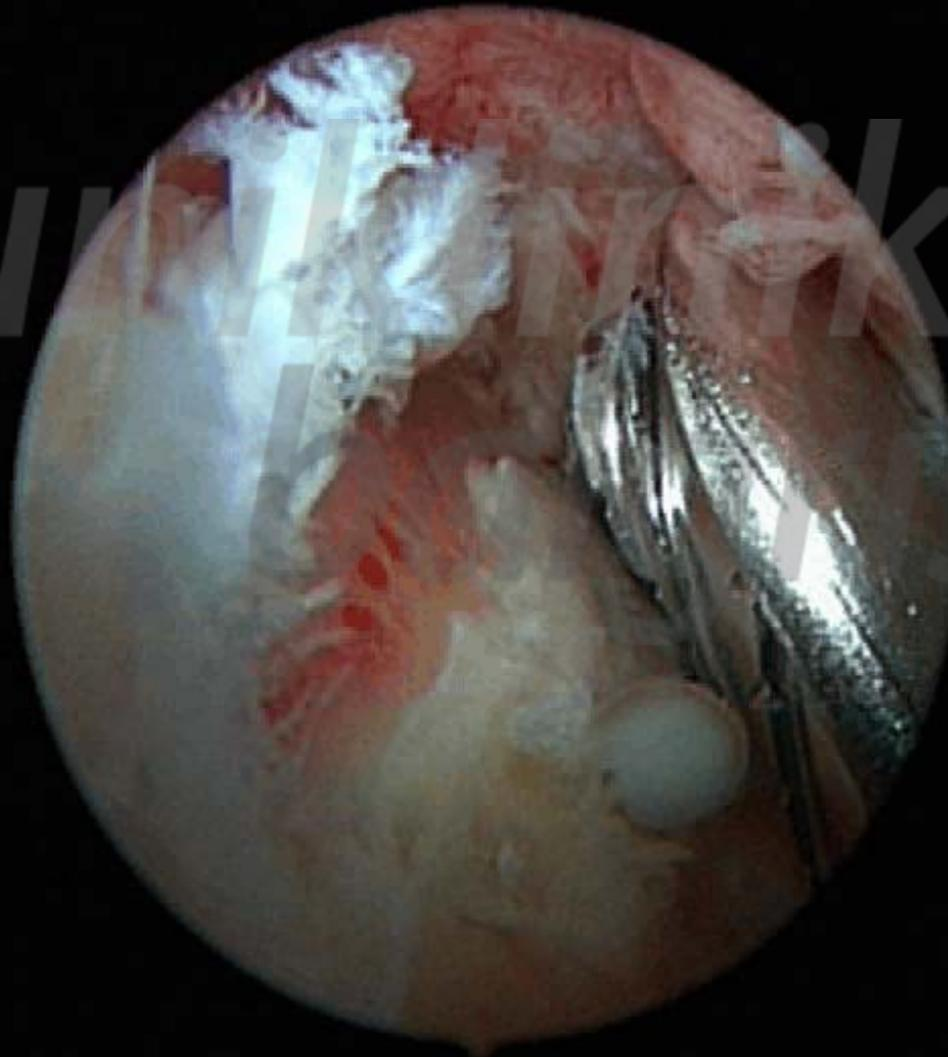

GUTE INDIKATIONEN





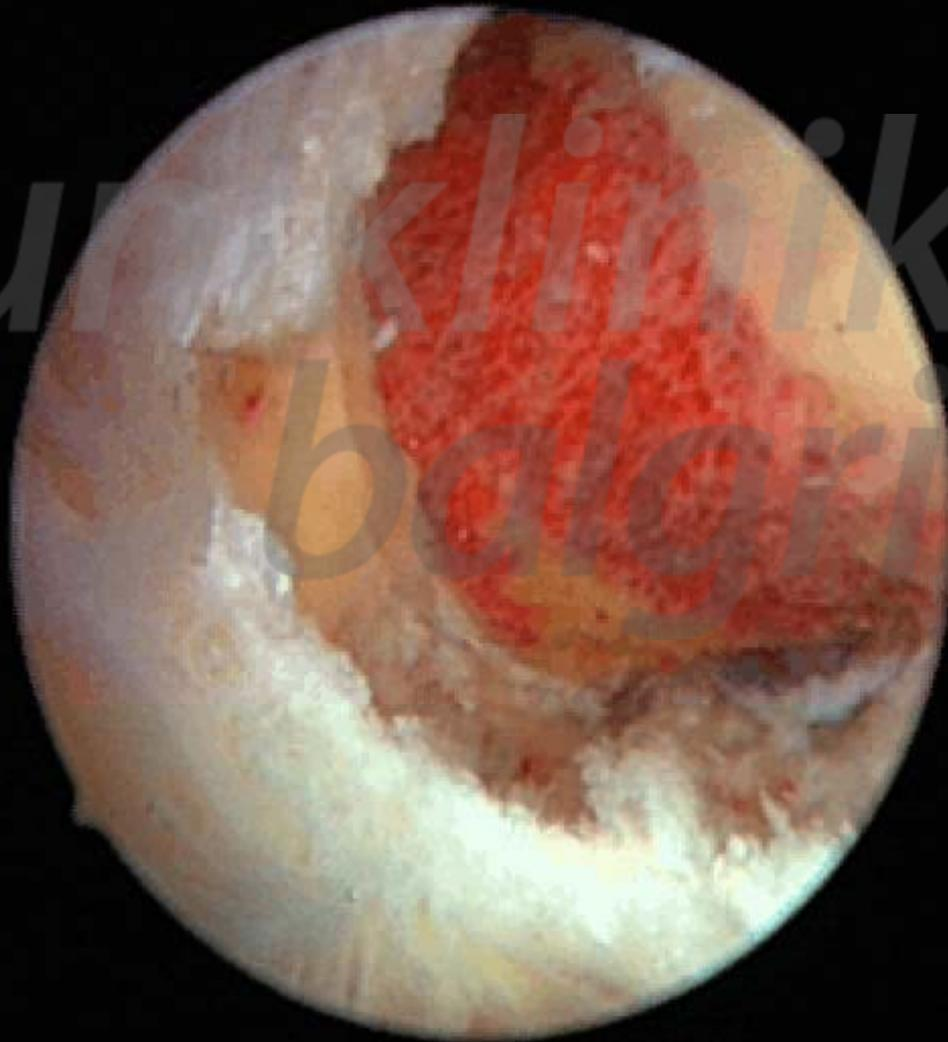

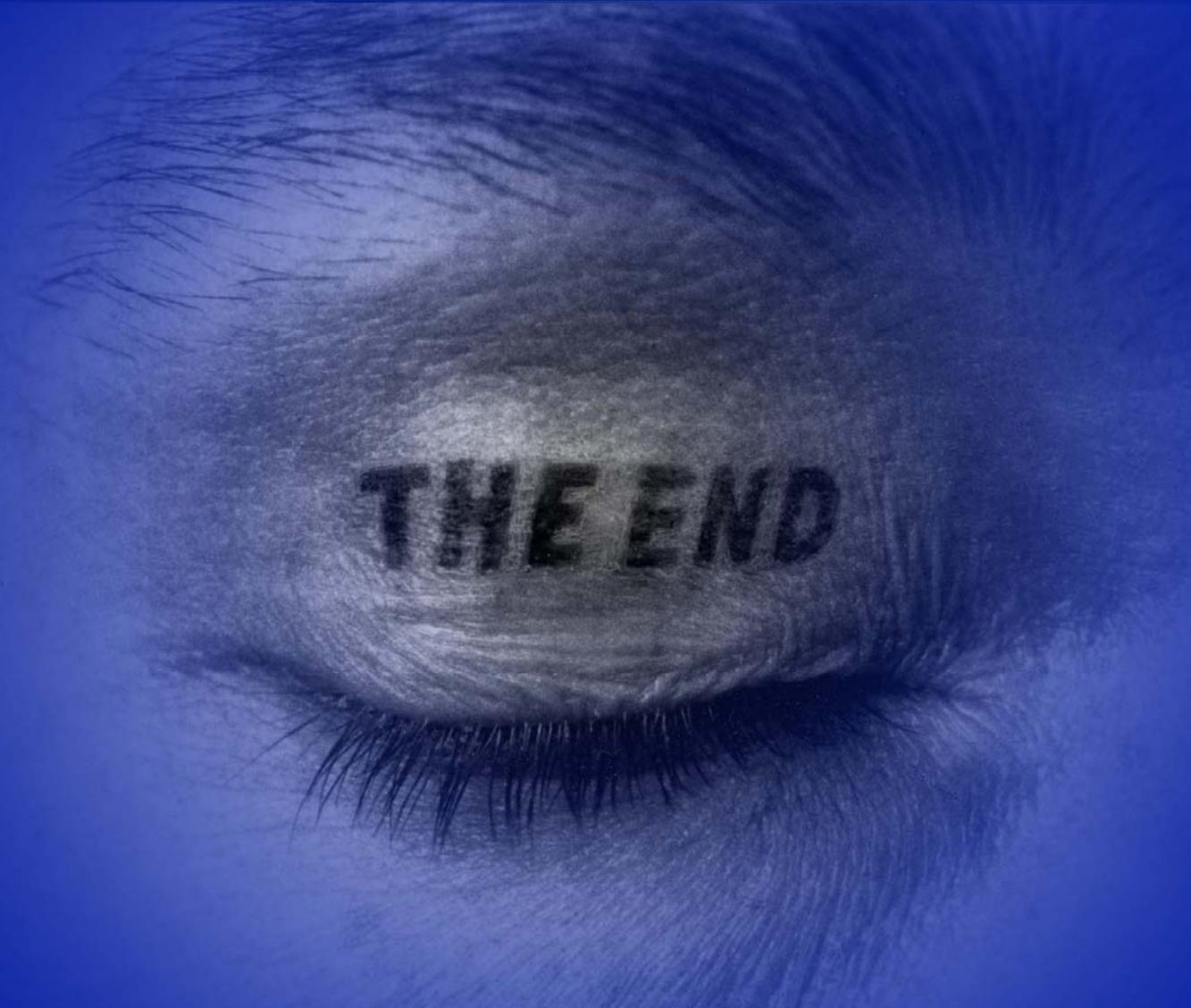

PINCER



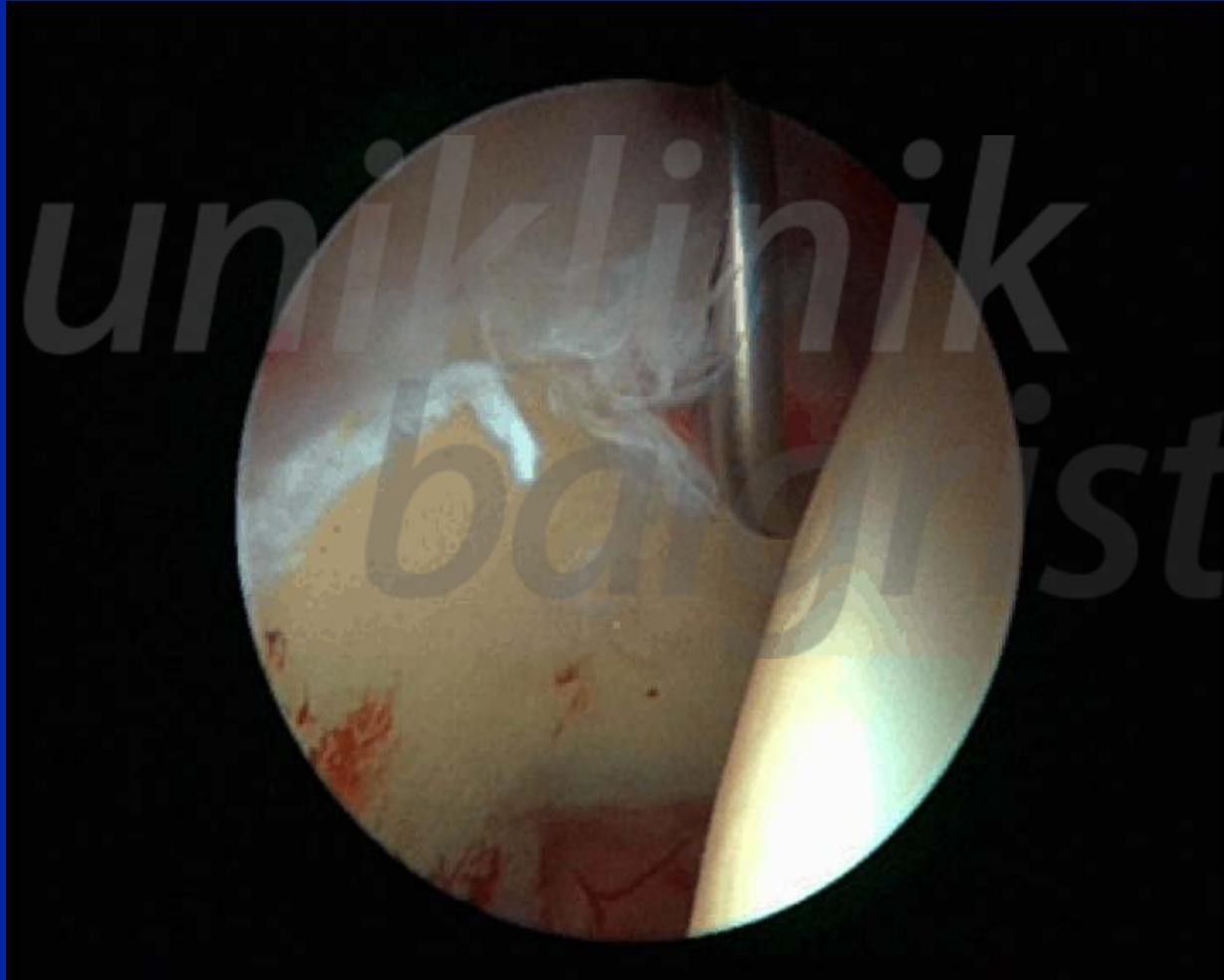

KOPF-HALS-ÜBERGANG

